

## Reduction of epidural fibrosis after laminectomy in rabbits by omental free graft

N. BRKLJACA BOTTEGARO, J. KOS, B. PIRKIC, O. SMOLEC, Z. GRABAREVIC, M. HOHSTETER, J. SELANEC, Z. VRBANAC

Faculty of Veterinary Medicine, University of Zagreb, Zagreb, Croatia

**ABSTRACT:** Epidural fibrosis is an extradural scar tissue formed after a laminectomy procedure. It is associated with persistent pain after spinal surgery and an increased risk of complications during revision surgery. The aim of this study was to determine the preventive effects of local application of an omental free graft in minimising spinal epidural fibrosis in a rabbit laminectomy model. Twenty two rabbits were randomly divided in two groups, a control group of seven and an experimental group of 15 animals. A dorsal laminectomy at levels L<sub>1</sub> to L<sub>3</sub> was performed on each rabbit of both groups. Prior to the laminectomy procedure, the animals from the experimental group were submitted to a laparotomy in order to obtain the free omental graft. The graft was then applied to the same animal at the dural defect. All rabbits were euthanised six weeks after surgery and spine segments L<sub>1</sub> to L<sub>3</sub> were removed. Histological sections were evaluated for fibrosis intensity at the laminectomy level, the adhesion degree between *dura mater* and fibrous tissue and the presence of the foreign body reaction. A statistically significant correlation was established for the foreign body reaction presence and belonging to the group, which can be explained by the omental effects on inflammation reduction and healing promotion. The degree of adhesion between the *dura mater* and fibrous tissue and the intensity of the fibrous tissue at the laminectomy level were lower in the experimental group although the differences were not statistically significant. The use of free omental grafts is thus a promising technique in epidural fibrosis prevention.

**Keywords:** spinal surgery; extradural fibrous tissue; omentum; rabbit model

Epidural fibrosis describes extradural fibrous tissue formation after a laminectomy procedure. Even today, the most quoted etiopathogenic theory is the one proposed by LaRocca and MacNab in 1974. They suggested that interspinal haemorrhage after a laminectomy constitutes a scaffold for the migration of fibroblasts from the periosteum and paraspinal muscles. Subsequently, granulation tissue forms and deposits collagen fibres. These collagen fibres finally mature into a dense fibrotic scar recognized as the “postlaminectomy membrane”. Epidural scar formation causes tractions on the *dura mater* and nerve roots, which results in lower back pain. Furthermore, it makes revision surgery more time-consuming and increases the risk of complications (Welch et al. 2002). Though extensive epidural scar adhesions can be removed and

nerve roots can be freed, the adhesions will recur after secondary surgery (Liu et al. 2002). Therefore, most authors consider preventing epidural fibrosis formation to be the best therapy (Griffet et al. 1992; Henderson et al. 1993; Golan et al. 1995; Sandoval and Hernandez-Vaquero 2008). Besides meticulous surgery and careful haemostasis as a preventive intraoperative measure, biomaterial implantation is of great importance as a mechanical barrier between *dura mater* and overlying tissue. It acts as a barrier for fibroblast migration that consequently reduces collagen deposition. Several materials have been tested as barriers with variable or limited success in preventing or lessening fibrosis formation. These have included fat grafts (Brant et al. 1983; Langenskiold and Valle 1985; Van Akkerveeken et al. 1986; Kanamori et al. 2001), polylactic acid mem-

Supported by the Croatian Ministry of Science, Education and Sport (Grant No. 053-0532053-2051).

branes (Lee and Alexander 1984), methyl metacrilate (Kuivila et al. 1988), vicryl mesh (Nussbaum et al. 1990), fibrin glue (Vaquero et al. 1993), silastic membranes and polytetrafluoroethylene barriers (DiFazio et al. 1995), dextrane 70 (Ceviz et al. 1997), mitomycin-C (Dogulu et al. 2003), hyaluronan (Akeson et al. 2005), oxidised regenerated cellulose (Temel et al. 2006), monoclonal antibodies against intercellular adhesion molecule (Sabuncuoglu et al. 2007), 10-hydroxycamptothectine (Sun et al. 2008), amniotic membranes (Tao and Fan 2009), chitin (Keskin and Esen 2010), methylene blue (Farrokhi et al. 2011) and liposome-encapsulated hydroxycamptothectin (Yang et al. 2011).

The omentum is a highly vascular organ with a rich source of angiogenic factors that promote blood vessel growth. The potent lymphatic system of the omentum can absorb large amounts of oedema fluids and remove metabolic wastes and toxic substances (Alagumuthu et al. 2006). Omentum is also rich in growth factors and stem cells that promote healing and tissue regeneration (Litbarg et al. 2007). Therefore, our hypothesis was that free omental graft would be a suitable interposition membrane which could reduce postoperative epidural fibrosis and consequent scar adhesion after laminectomy procedures. In the present study, we examined the effect of local application of free omental grafts on reducing epidural fibrosis in a rabbit laminectomy model.

## MATERIAL AND METHODS

### Animal population

Twenty two healthy male cross-bred rabbits, weighing 1950 to 2300 g, aged four months were used in this study. They were randomly divided in two groups: a control group of seven and an experimental group of 15 animals. All procedures were approved by the institutional animal care and use committees of the Faculty of Veterinary Medicine, University of Zagreb and the Croatian Ministry of Science, Education and Sport.

### Surgical procedures

Anaesthesia was induced by a combination of midazolam (Dormicum<sup>®</sup>, Roche, Switzerland) 1.5 mg/kg *i.m.*, phentanyl (Fentanyl<sup>®</sup>, Janssen Pharmaceutica

N.V., Beerse, Belgium) 0.06 mg/kg *i.m.* and medetomidine hydrochloride (Domitor<sup>®</sup>, Orion Pharma, Espoo, Finland) 0.2 mg/kg *i.m.*, followed by maintenance with a mixture of isoflurane (Forane<sup>®</sup>, Abbott Laboratories, SAD) and O<sub>2</sub> administered *via* a facemask. Prior to the laminectomy procedure the experimental group animals underwent laparotomy surgery in order to obtain the omental grafts of 5 × 10 mm. Each animal was then prepared for a dorsal laminectomy procedure. The surgical field was clipped and prepared with clorexidine soap and solution. The area was then draped in an aseptic manner. A midline skin incision was performed from the first lumbar vertebra (L<sub>1</sub>) to the third lumbar vertebra (L<sub>3</sub>) carried sharply down to the lumbosacral fascia, which was incised sharply to expose the spinous processes. The paraspinal musculature was subperiostally detached to expose the second lumbar vertebra. A total laminectomy was performed at the second lumbar vertebra (L<sub>2</sub>) vertebra in each animal by removing the spinous process with a Stille-Luer rongeur and the excision of the laminae with a pneumatic burr and fine neurosurgical punches. The laminectomy osseous defect was approximately 4 × 8 mm in size. The *ligamentum flavum* and epidural fat were removed and *dura mater* was exposed. The *dura mater* of the experimental group rabbits was covered with the free omental graft. In the control group of rabbits the *dura mater* remained uncovered. The wound was closed in three layers.

### Histological evaluation

All animals were euthanised six weeks after surgery. The spine segment from L<sub>1</sub> to L<sub>3</sub> was removed *en bloc* and fixed in 4% buffered formalin solution for five days. The specimen was then placed in decalcifying solution until decalcification was complete. The laminectomy site was then identified, its sections embedded in paraffin, and serial sections (3–5 µm) cut with a microtome and stained with haematoxylin and eosin (HE) for examination. The histological sections were evaluated microscopically by two professional pathologists, who were blind to the groups. In the histopathological evaluation, fibrosis intensity at the laminectomy level, adhesion degree between the *dura mater* and fibrous tissue and the level of foreign body reaction were investigated. The fibrosis intensity at the laminectomy level was scored as follows: 0 – no

reaction seen; 1 – mild reaction; 2 – moderate reaction; 3 – severe reaction. The scoring system used for the adhesion degree between the *dura mater* and fibrous tissue was: 0 – (0–5% fibrosis adherent to the *dura*), 1 – (5–35% fibrosis adherent to the *dura*), 2 – (35–70% fibrosis adherent to the *dura*), 3 – (greater than 70% of *dura* at injury site densely adhered). The level of the foreign body reaction was graded as 0 – no reaction seen; 1 – moderate reaction; 2 – severe reaction.

### Statistical analysis

Statistical analysis was performed using the Statistica program, version 6.0. Multiple regression analysis and comparison of percentage share between control and experimental groups were used for data analysis.  $P < 0.05$  was deemed statistically significant.

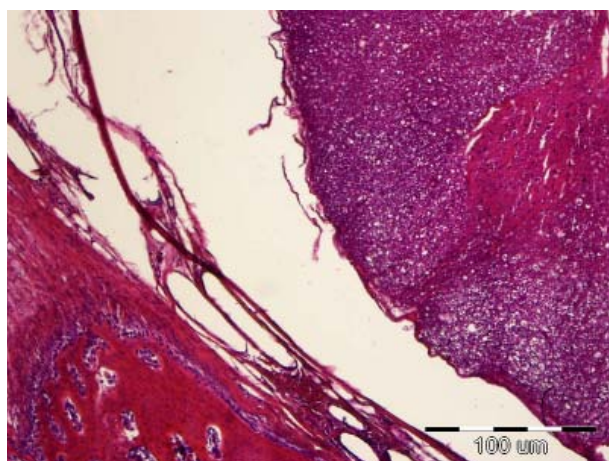

Figure 1. Adhesions between the *dura mater* and fibrous tissue; control group (HE)

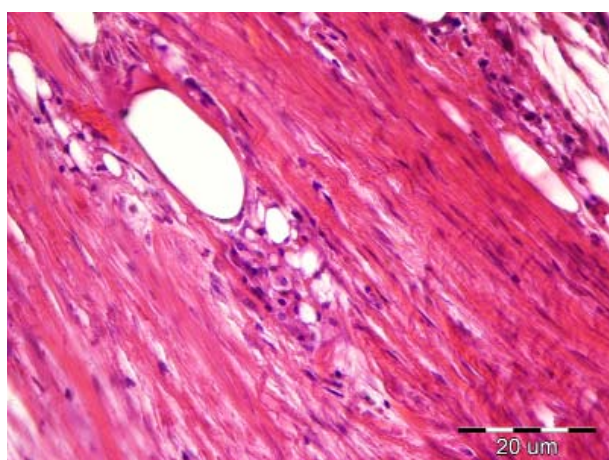

Figure 3. Dense fibrous tissue; control group (HE)

## RESULTS

### Clinical observation

At the time of sacrifice all animals were active and ambulatory and no neurological deficits were seen. There were no signs of infection and all wounds were well healed within 10 days in both animal groups.

### Histological findings

There were signs of fibrotic tissue in all the specimens at the laminectomy level. No bone regeneration was demonstrated in any group. The fibrotic tissue appeared more prominent in the control group with the fibrous tissue densely populated with fibroblasts and frequently attached to the *dura*

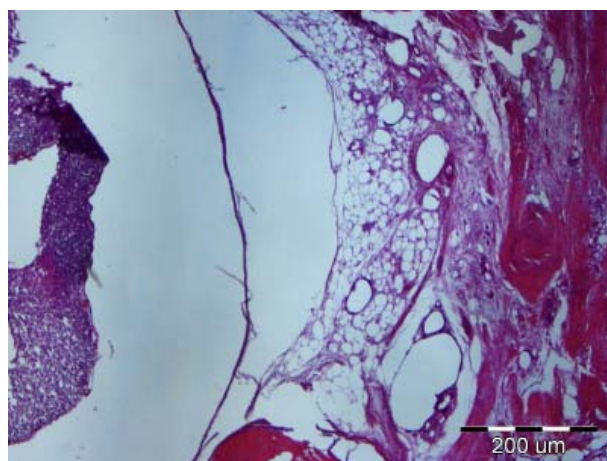

Figure 2. *Dura mater* free of adhesions; experimental group (HE)

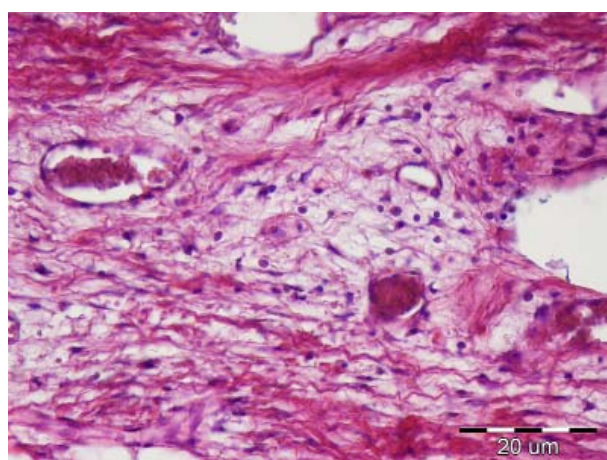

Figure 4. Low density fibrous tissue; experimental group (HE)

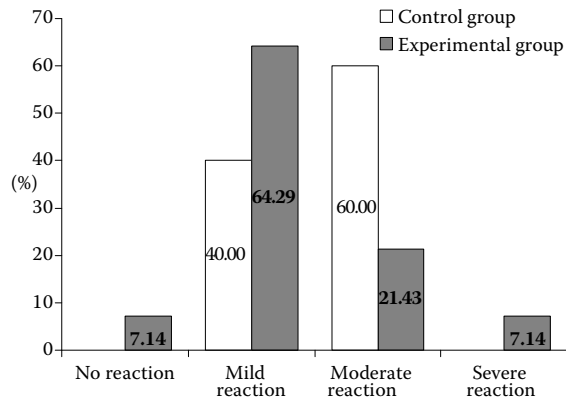

Figure 5. Comparison of fibrosis intensity at the laminectomy level

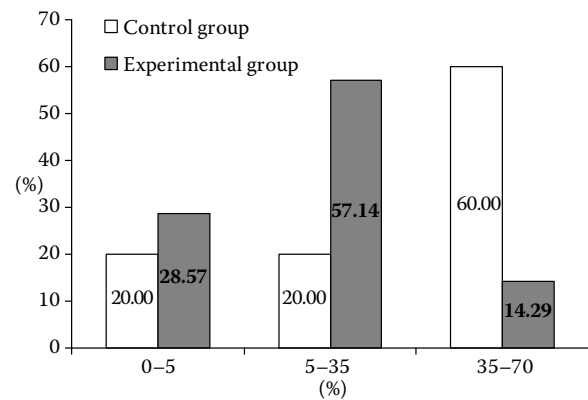

Figure 6. Comparison of adhesion degree percentage between *dura mater* and fibrous tissue

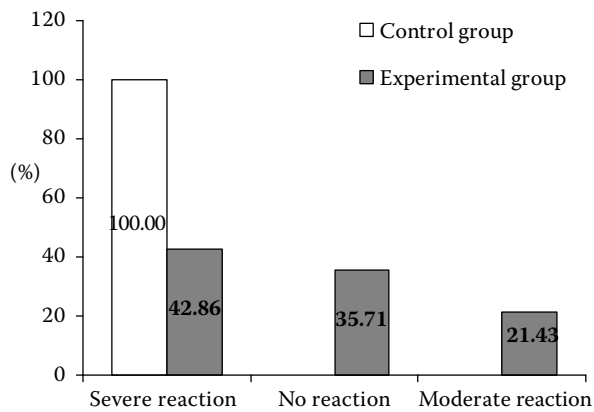

Figure 7. Comparison of the levels of foreign body reactions

*mater*. In contrast, the experimental sites revealed less pronounced fibrosis and less scar tissue attached to the *dura*. The representative histological images for each group are shown in Figures 1–4.

The correlation coefficients of multiple regression analysis and their significance for all parameters in correlation with the groups are shown in Table 1.

Parameter comparison between the control and experimental group are presented in Figures 5–7.

## DISCUSSION

Epidural fibrosis is one of the most common problems associated with spinal surgery. In this condition scar tissue adheres to the *dura mater* or nerve roots are formed in order to repair the local defect of the vertebral lamina created by the laminectomy. However, this scar formation may be compressive and restrict the mobility of the nerve root which often leads to an unfavourable clinical outcome (North et al. 1991; Songer et al. 1995; Ross et al. 1996). Concurrently epidural fibrosis increases the hazards of revision spine surgery and contributes to the occurrence of the “failed back surgery syndrome” (Robertson 1996; Ross et al. 1996; Chan and Peng 2011).

In studies evaluating the prevention of epidural fibrosis, many treatment strategies have been de-

Table 1. Correlation coefficients of multiple regression analysis and their significance for all parameters in correlation with group determination

|                         | Fibrosis intensity at the laminectomy level | Adhesion degree between <i>dura mater</i> and fibrous tissue | The level of foreign body reaction |
|-------------------------|---------------------------------------------|--------------------------------------------------------------|------------------------------------|
| Multiple R              | 0.207880                                    | 0.329502                                                     | 0.462528                           |
| Multiple R <sup>2</sup> | 0.043214                                    | 0.108571                                                     | 0.213932                           |
| Adjusted R <sup>2</sup> | –0.013067                                   | 0.056134                                                     | 0.167693                           |
| F(13.31)                | 0.767824                                    | 2.070513                                                     | 4.626631                           |
| P                       | 0.393105                                    | 0.168329                                                     | <b>0.046154</b>                    |
| s.e.                    | 0.688440                                    | 0.724134                                                     | 0.701140                           |

scribed with variable or limited success in preventing scar formation and reducing epidural adhesion without compromising the wound healing process. These have included the interposition of a physical barrier to limit the migration of fibroblasts from the musculature to the exposed *dura mater* in the early healing phase (Tatsui et al. 2006). For this purpose several biological and synthetic materials have been used. One of the most commonly used materials is a free fat graft (Kanamori et al. 2001). Several authors have noted promising results with its use (Yonk-Hing et al. 1980; Henderson et al. 1993). However, the use of the free fat graft is not without complications, such as seroma formation, infection in the donor area, scar dimpling, limited laminectomy area coverage, and the migration of the graft, which have been implicated as causes of cauda equina syndrome in several cases (Cabezudo et al. 1985; Yamagami et al. 1993; Imran and Halim 2005).

The omental graft is frequently used in neurosurgery due to its high ability to provoke revascularisation and thus allow the underlying and adjacent brain to receive increased blood flow, oxygen, omental neurotransmitters and neurotrophic factors (Alagumuthu et al. 2006). Moreover, pedicled or free omental grafts can be transposed to the lumbar subarachnoid space to resorb cerebrospinal fluid (Goldsmith 1994; Normington et al. 1996).

In the present study, omental free graft was selected as a barrier because of its biocompatibility and easy manipulation. We have chosen the application of a free omental graft because the use of a walking graft is more complicated and it is proven that free omental grafts maintain their volume and properties (Cuice et al. 2003). Reports in the literature (Langenskiöld and Kiviluoto 1976; Temel et al. 2006) agree that significant bone regeneration will occur about nine weeks postoperatively in rabbit models. Therefore, this study limited the evaluation period of epidural fibrosis to only six weeks to eliminate the confounding variability in of bone growth.

The effect of the free omental graft was histologically evaluated through three parameters. The fibrosis density at the laminectomy level represented the degree of fibroblast proliferation and therefore scar tissue formation. The degree of adhesion between the *dura mater* and fibrous tissue was used to estimate the capability of forming a mechanical barrier between the *dura mater* and underlying tissue. The presence or absence of foreign body response was an indicator of the free omental graft

efficacy in preventing inflammatory reactions. It consists in preventing the penetration of inflammatory cells and prostaglandine release, which has a direct effect on fibroblast hyperplasia and scar tissue formation.

In this study a decrease in the fibrosis density at the laminectomy level and in the degree of adhesion between the *dura mater* and fibrous tissue were found. This can be explained by the omentum's haemostatic features, in particular with the property of increasing protrombin activation and the faster conversion of fibrinogen into fibrin (Logmans et al. 1996). This leads to the faster formation of smaller clots, which would consequently become a mold for the epidural fibrotic tissue. We noticed that the level of foreign body reaction was significantly lower with the application of the free omental graft. We assume it was due to the known omental anti-inflammatory properties (Alagumuthu et al. 2006), as well as its positive effect on regeneration and healing (Litbarg et al. 2007).

We have reported that epidural fibrosis can be developed experimentally in the rabbit model after lumbar laminectomy. The results of this study show free omental grafts to be safe and well tolerated in the rabbit model and to significantly reduce foreign body reactions and also reduce both the formation and direct contact of the fibrotic tissue with the underlying *dura mater*.

The goal of laminectomy is to reduce the increased pressure in the spine caused by oedema formation. Free omental graft application at the laminectomy site absorbs blood and oedematous fluid (Goldsmith 2009), thus participating not only in preventing epidural fibrosis but also potentially in the healing of the spinal cord.

In conclusion, our study suggests that free omental grafts are effective anti-scar adhesion materials, which can decrease adhesion tenacity and scar size at the site of epidurals. Our findings also indicate the potential of applying free omental grafts in clinical practice in order to minimise postoperative complications.

## Acknowledgement

This research was carried out in accordance with the Faculty of Veterinary Medicine, University of Zagreb and supported by the Croatian Ministry of Science, Education and Sport (Grant No. 053-0532053-2051).

## REFERENCES

- Akeson WH, Massie JB, Huang B, Giuera A, Sah R, Garfin SR, Kim CW (2005): Topical high-molecularweight hyaluronan and a roofing barrier sheet equally inhibit postlaminectomy fibrosis. *Spine Journal* 5, 180–190.
- Alagumuthu M, Bhupati DB, Pattanayak PS, Rasananda M (2006): The omentum: a unique organ of exceptional versatility. *Indian Journal of Surgery* 68, 136–141.
- Brant MS, Bremer AM, Nguyen TQ (1983): Autogenetic fat transplants in the epidural place in routine lumbar spine surgery. *Neurosurgery* 13, 367–370.
- Cabezudo JM, Lopez A, Bacci F (1985): Symptomatic root compression by a free fat transplant after hemilaminectomy: case report. *Journal of Neurosurgery* 63, 633–635.
- Ceviz A, Arslan A, Ak HE, Inaloz S (1997): The effect of urokinase in preventing the formation of epidural fibrosis and/or leptomeningeal arachnoiditis. *Surgical Neurology* 47, 124–127.
- Chan CW, Peng P (2011): Failed back surgery syndrome. *Pain Medicine* 12, 577–606.
- Cuice C, Seddiq F, Fodor M, Constantinescu D, Todoran M, Andercou A, Demco D (2003): Omental free-tissue transfer: indications and results from personal experience. *Microsurgery* 23, 198–205.
- Difazio FA, Nicolas JB, Pope MH, Frymoyer JW (1995): The use of expanded polytetrafluoroethylene as an interpositional membrane after lumbar laminectomy. *Spine* 20, 986–991.
- Dogulu F, Kurt G, Emmez H, Erdem O, Menis L, Baykander K, Ceviker N (2003): Topical mitomycin-C induced inhibition of postlaminectomy peridural fibrosis in rabbits. *Journal of Neurosurgery Spine* 99, 76–79.
- Farrokhi MR, Vasei M, Fareghbal S, Farrokhi N (2011): The effect of methylene blue on peridural fibrosis formation after laminectomy in rats: an experimental novel study. *Spine Journal* 11, 147–152.
- Golan A, Maymon R, Winograd I, Bukovsky I (1995): Prevention of post-surgical adhesion formation using aspirin in a rodent model: a preliminary report. *Human Reproduction* 10, 1797–1800.
- Goldsmith HS (1994): Brain and spinal cord revascularisation by omental transposition. *Neurological Research* 16, 159–162.
- Goldsmith HS (2009): Treatment of acute spinal cord injury by omental transposition: a new approach. *Journal of the American College of Surgeons* 208, 289–292.
- Griffet J, Bastiani F, Hofman P, Argenson C (1992): Prevention of scar formation by polyglactin 910 (Vicryl) mesh after lumbar laminectomy in the rat. *Revue de Chirurgie Orthopédique et Réparatrice de l'Appareil Moteur* 78, 365–371.
- Henderson R, Weir B, Davis L, Mielke B, Grace M (1993): Attempted experimental modification of the postlaminectomy membrane by local instillation of recombinant tissue plasminogen activator gel. *Spine* 18, 1268–1272.
- Imran Y, Halim Y (2005): Acute cauda equina syndrome secondary to free fat graft following spinal decompression. *Singapore Medical Journal* 46, 25–27.
- Kanamori M, Kawaguchi Y, Ohmori K, Kimura T, Tsuji H, Matsui H (2001): The fate of autogenous free-fat grafts after posterior lumbar surgery. Part 1. A post-operative serial magnetic resonance imaging study. *Spine* 26, 2258–2263.
- Keskin F, Esen H (2010): Comparison of the effects of an adhesion barrier and chitin on experimental epidural fibrosis. *Turkish Neurosurgery* 20, 457–463.
- Kuivila TE, Berry JL, Bell GR, Steffee AD (1988): Heparinized materials for control of the formation of the laminectomy membrane in experimental laminectomies in dogs. *Clinical Orthopaedics and Related Research* 236, 166–173.
- Langenskiöld A, Kiviluoto O (1976): Prevention of epidural scar formation after operations on the lumbar spine by means of free fat transplants. A preliminary report. *Clinical Orthopaedics and Related Research* 115, 92–95.
- Langenskiöld A, Valle M (1985): Epidurally placed free fat grafts visualised by CT scanning 15–18 years after discectomy. *Spine* 10, 97–98.
- LaRocca H, MacNab I (1974): The laminectomy membrane. *Journal of Bone and Joint Surgery* 56, 546–550.
- Lee CK, Alexander H (1984): Prevention of postlaminectomy scar formation. *Spine* 9, 305–312.
- Litbarg NO, Gudehithlu KP, Sethupathi P, Arruda JAL, Dunea G, Singh AK (2007): Activated omentum becomes rich in factors that promote healing and tissue regeneration. *Cell and Tissue Research* 328, 487–497.
- Liu S, Boutrand JP, Bittoun J, Tadie M (2002): A collagen-based sealant to prevent in vivo reformation of epidural scar adhesions in an adult rat laminectomy model. *Journal of Neurosurgery* 97, S69–74.
- Logmans A, Schoenmakers CHH, Haensel SM, Koolhoven I, Trimbois JB, Van Lent M, Ingen HE (1996): High tissue factor concentration in the omentum, a possible cause of its hemostatic properties. *European Journal of Clinical Investigation* 26, 82–83.
- Normington EY, Papay FA, Yetman RJ (1996): Treatment of recurrent cerebrospinal fluid rhinorrhea with a free vascularised omental flap: a case report. *Plastic and Reconstructive Surgery* 98, 514–519.

- North RB, Cambell JM, James CS, Comover-Walker MK, Wang H, Piantadosi S, Rybock JD, Long DM (1991): Failed back surgery syndrome: 5 year follow up in 102 patients undergoing repeated operation. *Neurosurgery* 28, 685–691.
- Nussbaum CE, McDonald JV, Baggs RB (1990): Use of Vicryl (polyglactin 910) mesh to limit epidural scar formation after laminectomy. *Neurosurgery* 28, 685–691.
- Robertson JT (1996): Role of peridural fibrosis in the failed back: a review. *European Spine Journal* 5, S2–6.
- Ross JS, Robertson JT, Frederickson RC (1996): Association between peridural scar and recurrent radicular pain after lumbar discectomy: magnetic resonance evaluation. ADCON-L European Study Group. *Neurosurgery* 38, 855–861.
- Sabuncuoglu H, Bavbek M, Sabuncuoglu B, Gadelha E, Kose K, Preul M (2007): Attenuation of postlaminectomy epidural fibrosis with monoclonal antibodies intercellular adhesion molecule-1 and CD-18. *Spine Journal* 7, 459–465.
- Sandoval MA, Hernandez-Vaquero D (2008): Preventing peridural fibrosis with nonsteroidal anti-inflammators drugs. *European Spine Journal* 17, 451–455.
- Songer MN, Rauschnig W, Carson, Pandit SM (1995): Analysis of peridural scar formation and its prevention after lumbar laminotomy and discectomy in dogs. *Spine* 20, 571–580.
- Sun Y, Wang L, Sun S, Liu B, Wu N, Cao X (2008): The effect of 10-hydroxycamptothecin in preventing fibroblast proliferation and epidural scar adhesion after laminectomy in rats. *European Journal of Pharmacology* 593, 44–48.
- Tao H, Fan H (2009): Implantation of amniotic membrane to reduce postlaminectomy epidural adhesions. *European Spine Journal* 18, 1202–1212.
- Tatsui CE, Martinez G, Li X, Pattany P, Levi AD (2006): Evaluation of DuraGen in preventing peridural fibrosis in rabbits. *Journal of Neurosurgery Spine* 4, 51–59.
- Temel S, Ozturk C, Temiz A, Ersozlu S, Aydinli U (2006): A new material for prevention of epidural fibrosis after laminectomy: oxidized regenerated cellulose (interceed), an absorbable barrier. *Journal of Spinal Disorders and Techniques* 19, 270–275.
- Van Akkerveeken PF, Van de Kraan W, Muller JW (1986): The fate of free fat graft. *Spine* 11, 501–504.
- Vaquero J, Arias A, Oya S, Martinez R, Zurita M (1993): Effect of fibrin glue on postlaminectomy scar formation. *Acta Neurochirurgica* 120, 159–163.
- Welch WC, Thomas KA, Cornwall GB, Gerszten PC, Toth JM, Nemoto EM, Turner AS (2002): Use of polylactide resorbable film as an adhesion barrier. *Journal of Neurosurgery* 97, 413–422.
- Yang J, Ni B, Liu J, Zhu L, Zhou W (2011): Application of liposome-encapsulated hydroxycamptothecin in the prevention of epidural scar formation in New Zealand white rabbits. *Spine Journal* 11, 218–223.
- Yamagami T, Matsui H, Tsuji H, Ichimura K, Sano A (1993): Effects of laminectomy and retained extradural foreign body on cauda equina adhesion. *Spine* 18, 1774–1781.
- Yonk-Hing K, Reilly J, De Korompay V, Kirkaldy-Willis WH (1980): Prevention of nerve adhesion after laminectomy. *Spine* 5, 59–64.

Received: 2011–12–21

Accepted after corrections: 2013–02–01

---

Corresponding Author:

Name: Nika Brkljaca Bottegare, University of Zagreb, Faculty of Veterinary Medicine, Surgery, Orthopedic and Ophthalmology Clinic, Heinzelova 55, 10 000 Zagreb, Croatia  
Tel. +38 598 898 401, E-mail: nikabb@vef.hr

---